Bones of the Skull



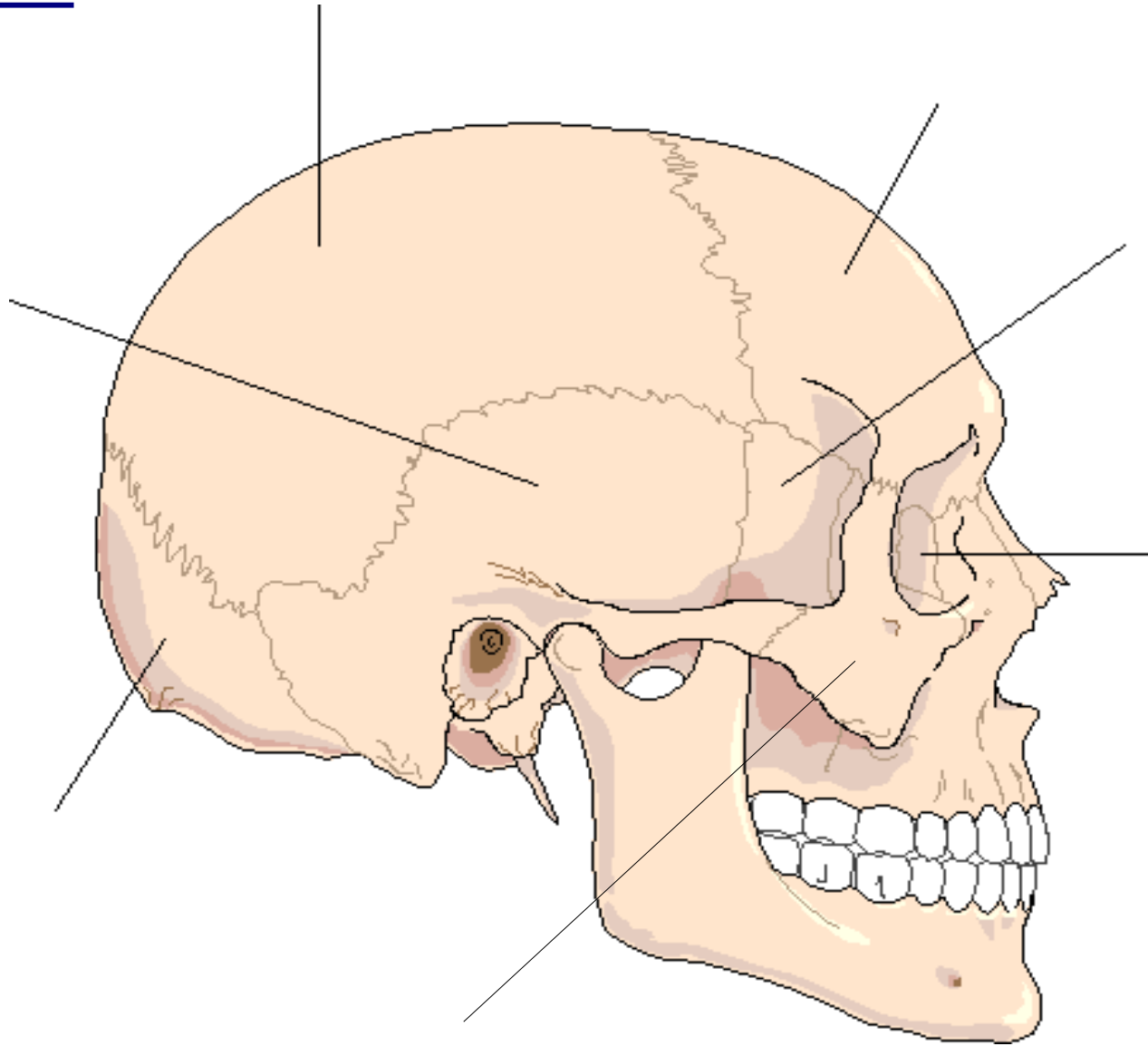

Sutures of the Skull



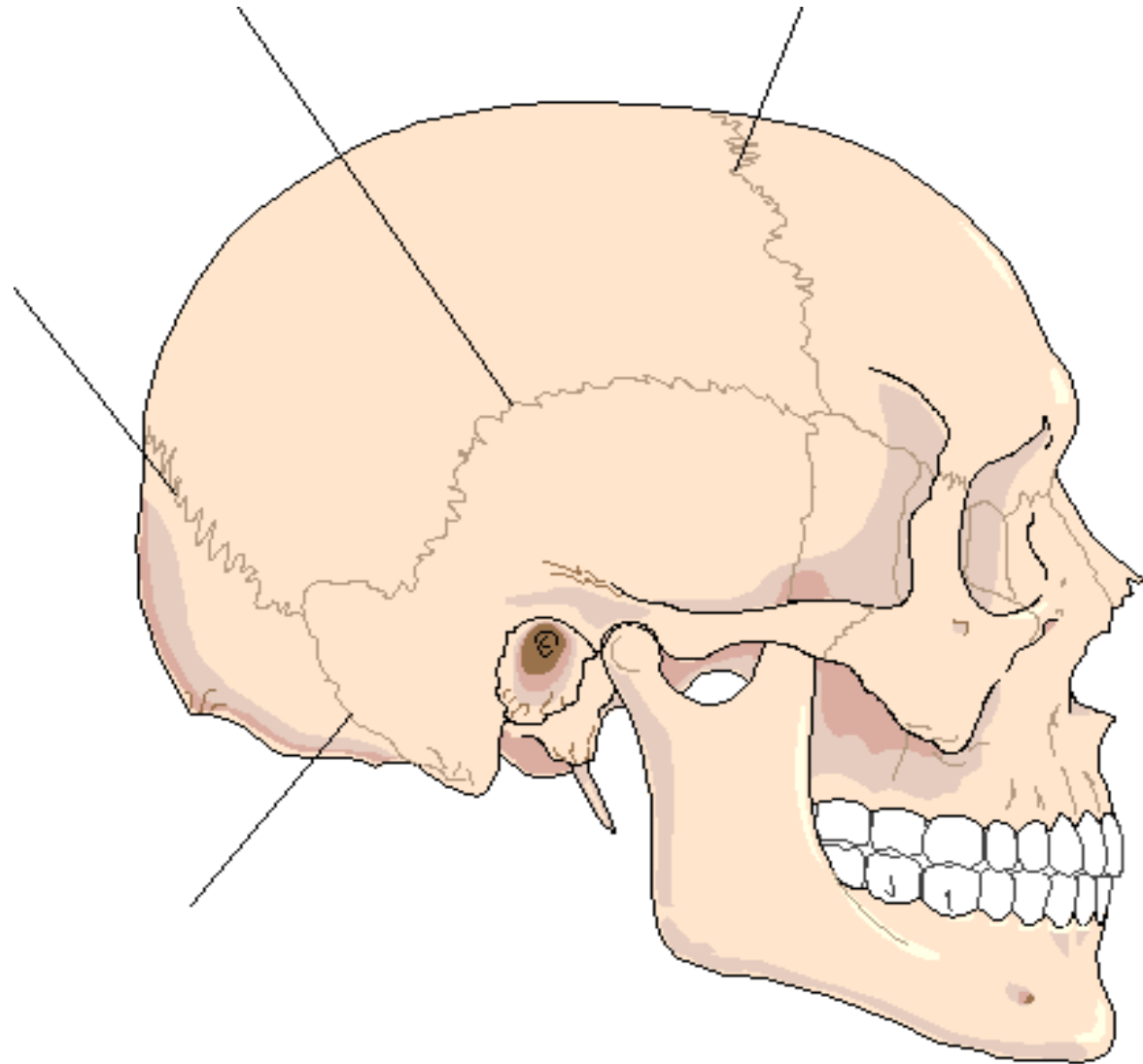

Markings of the Skull



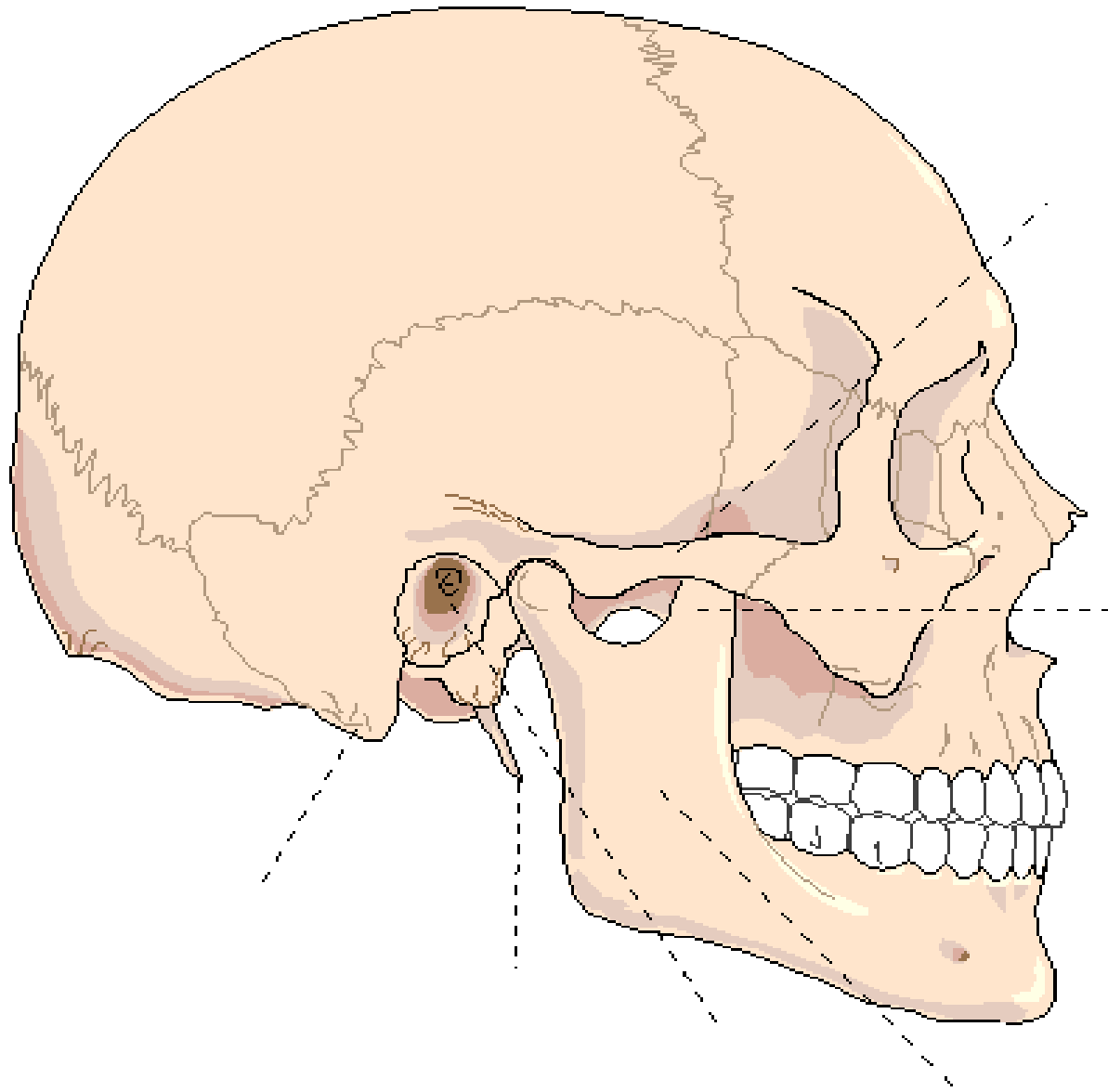

Bones of the Face



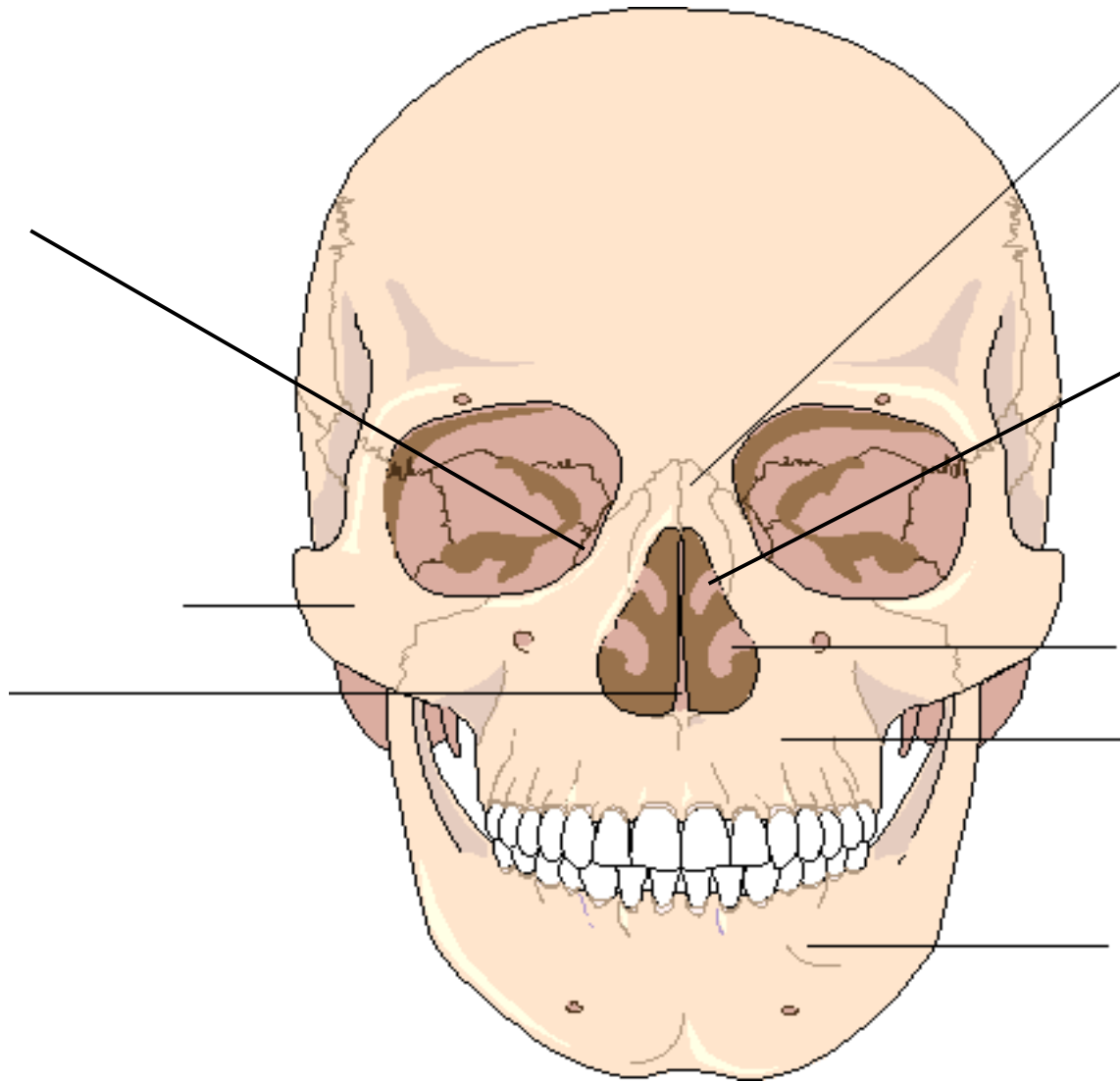

Inferior Superficial Skull

