Vertebral Column

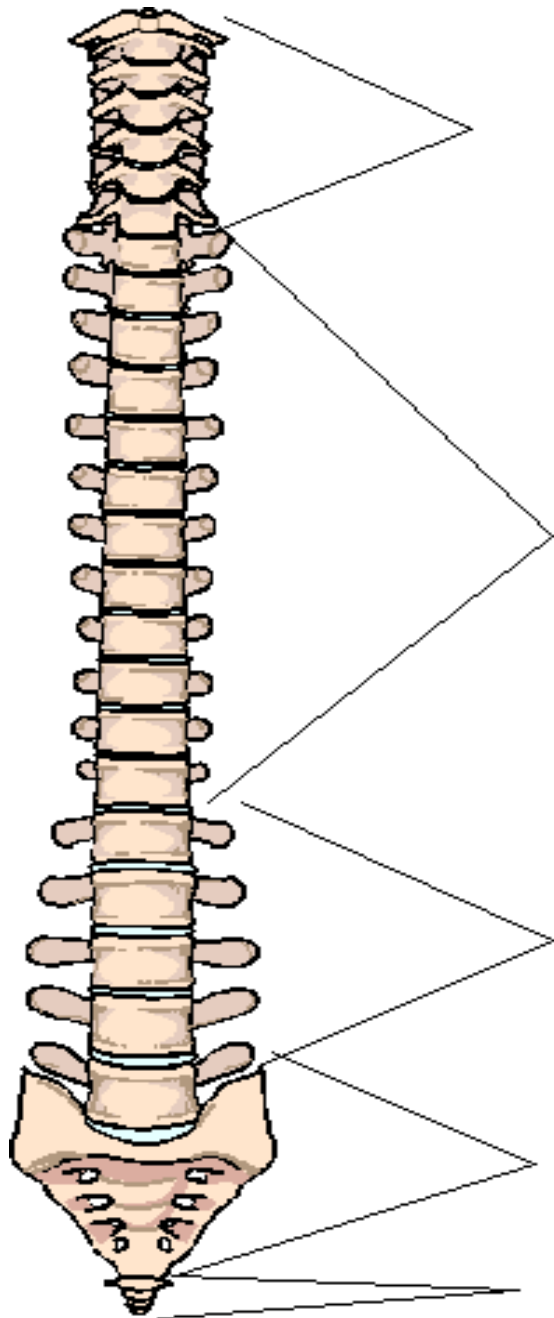

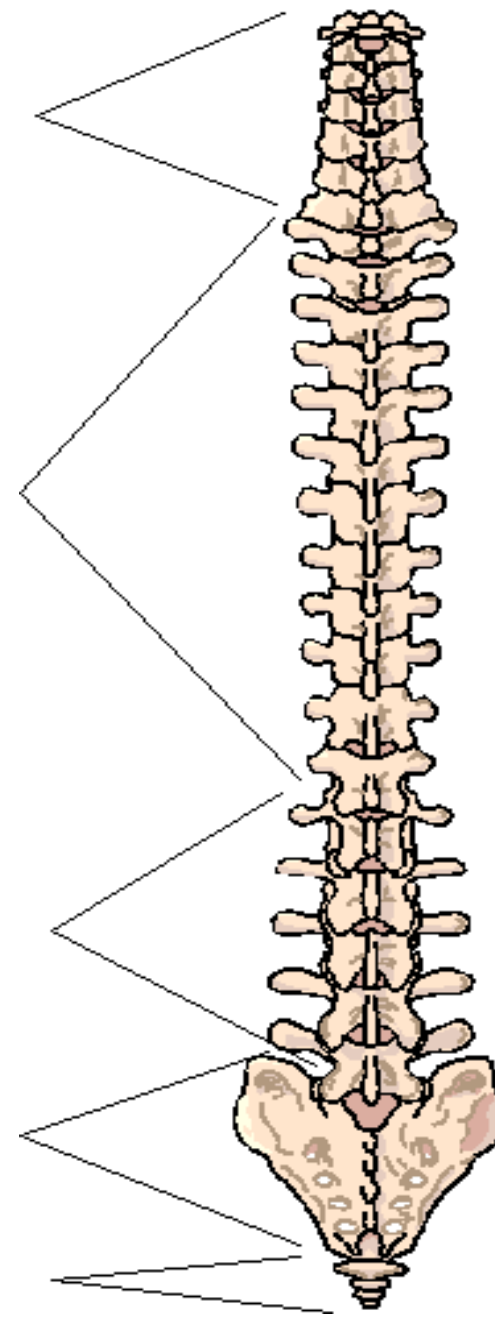

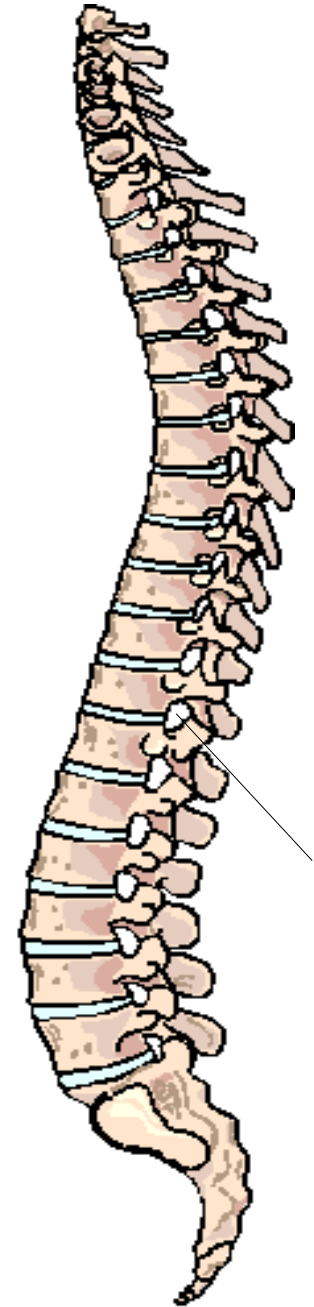

Vertebral Disc

Disc with spinal cord & nerves



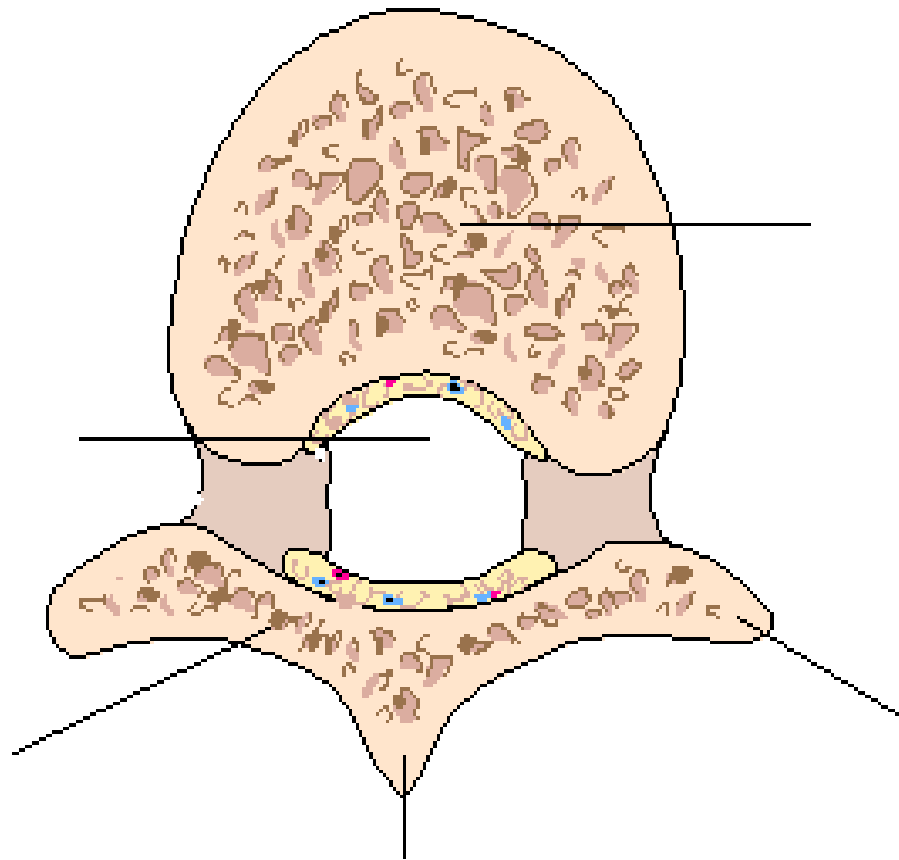

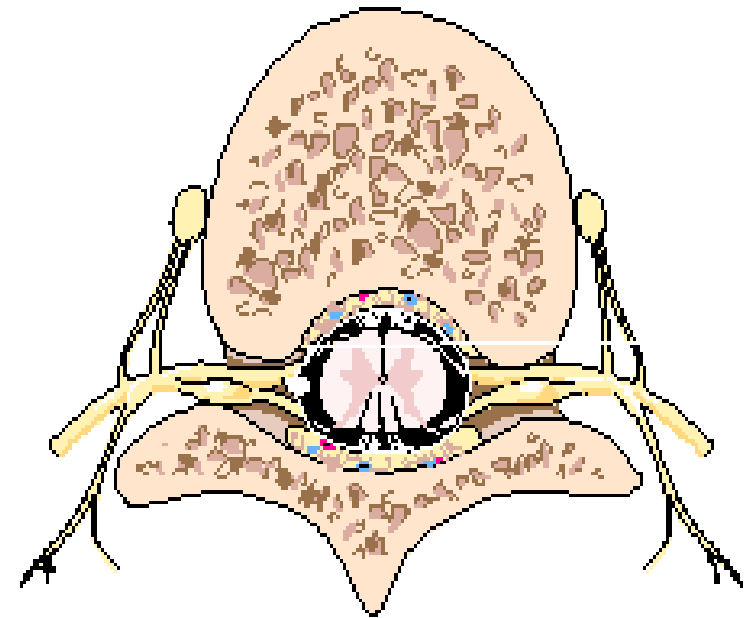

Intervertebral Disc



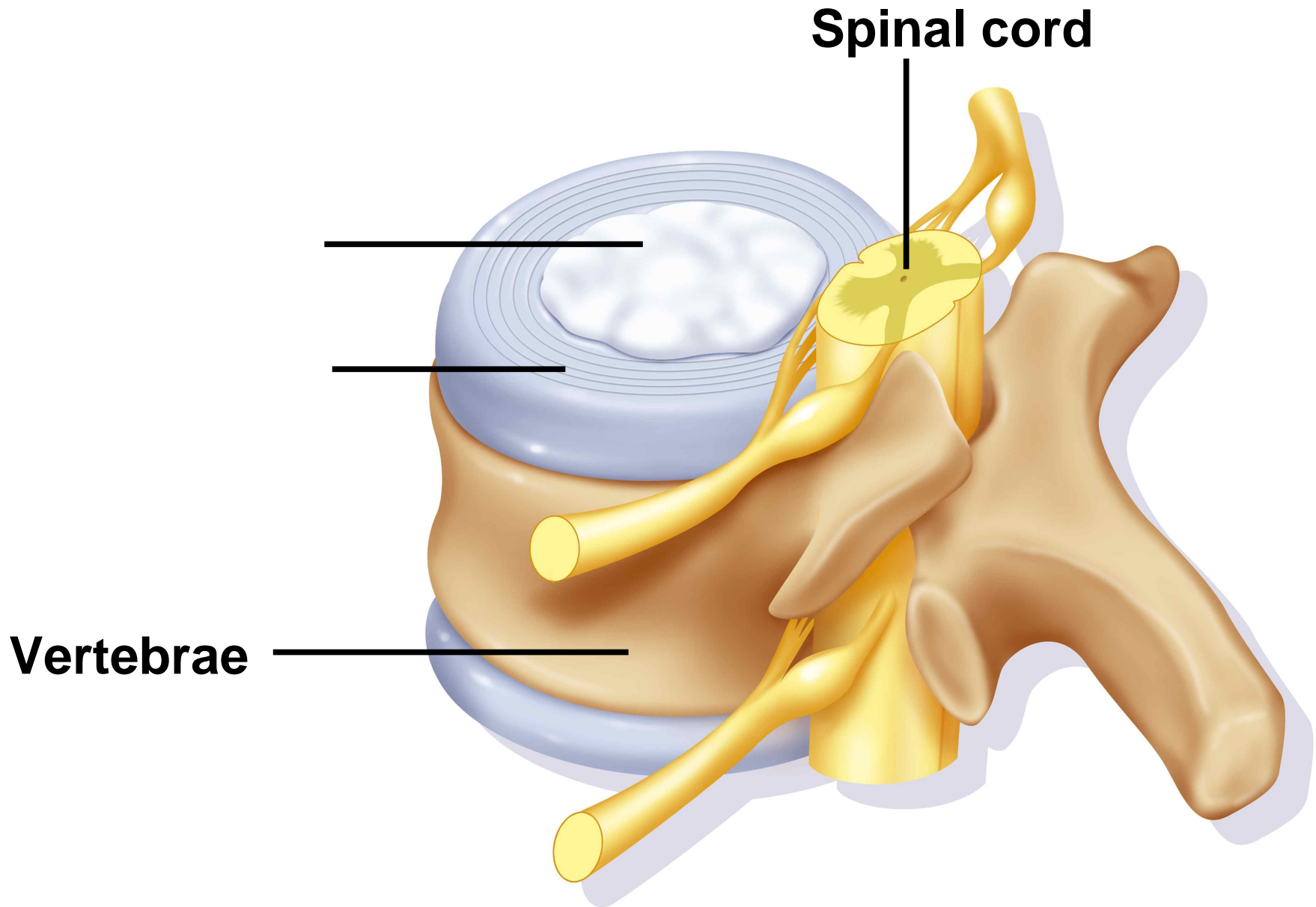

Thorax



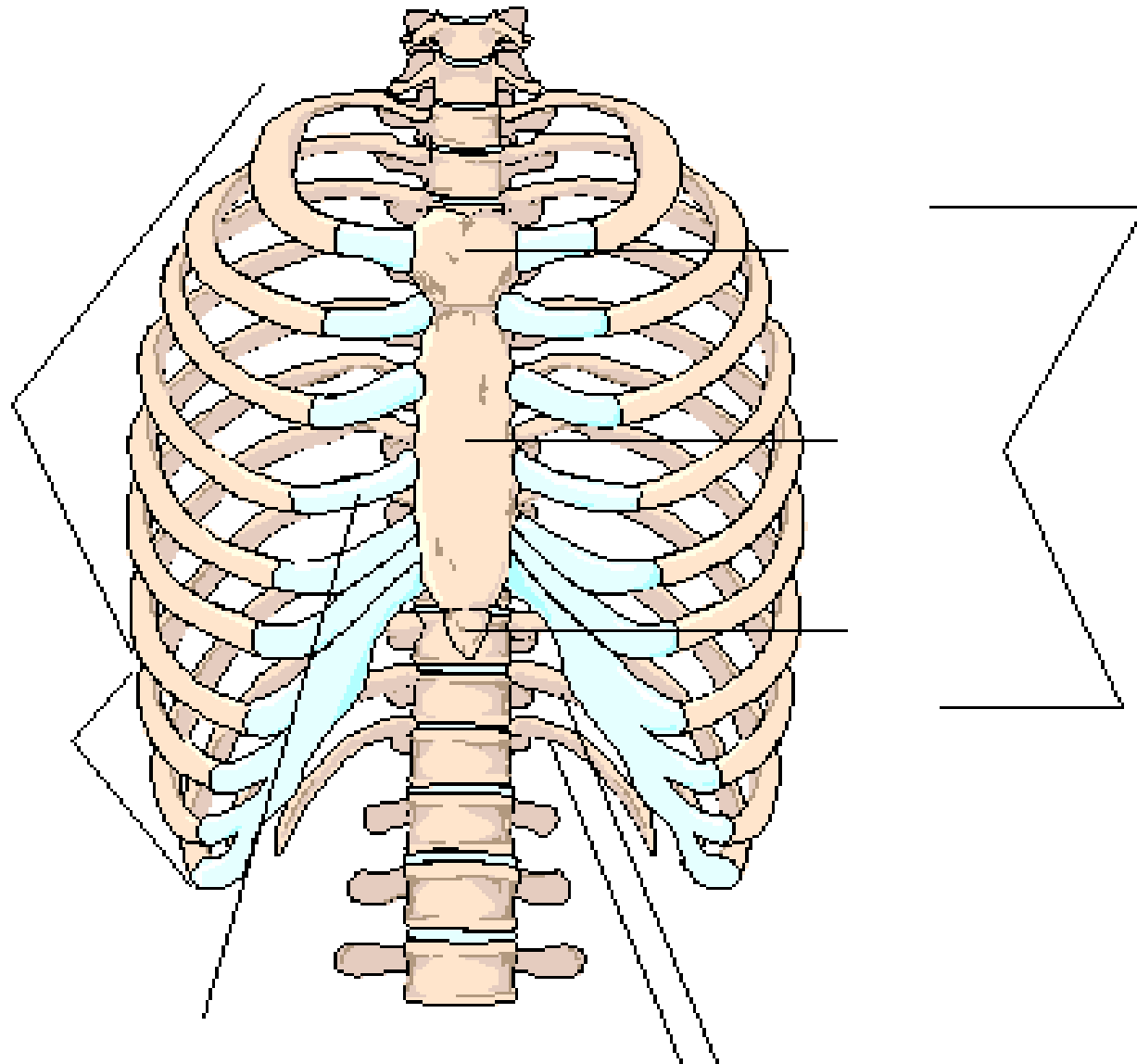

Sternum Markings

